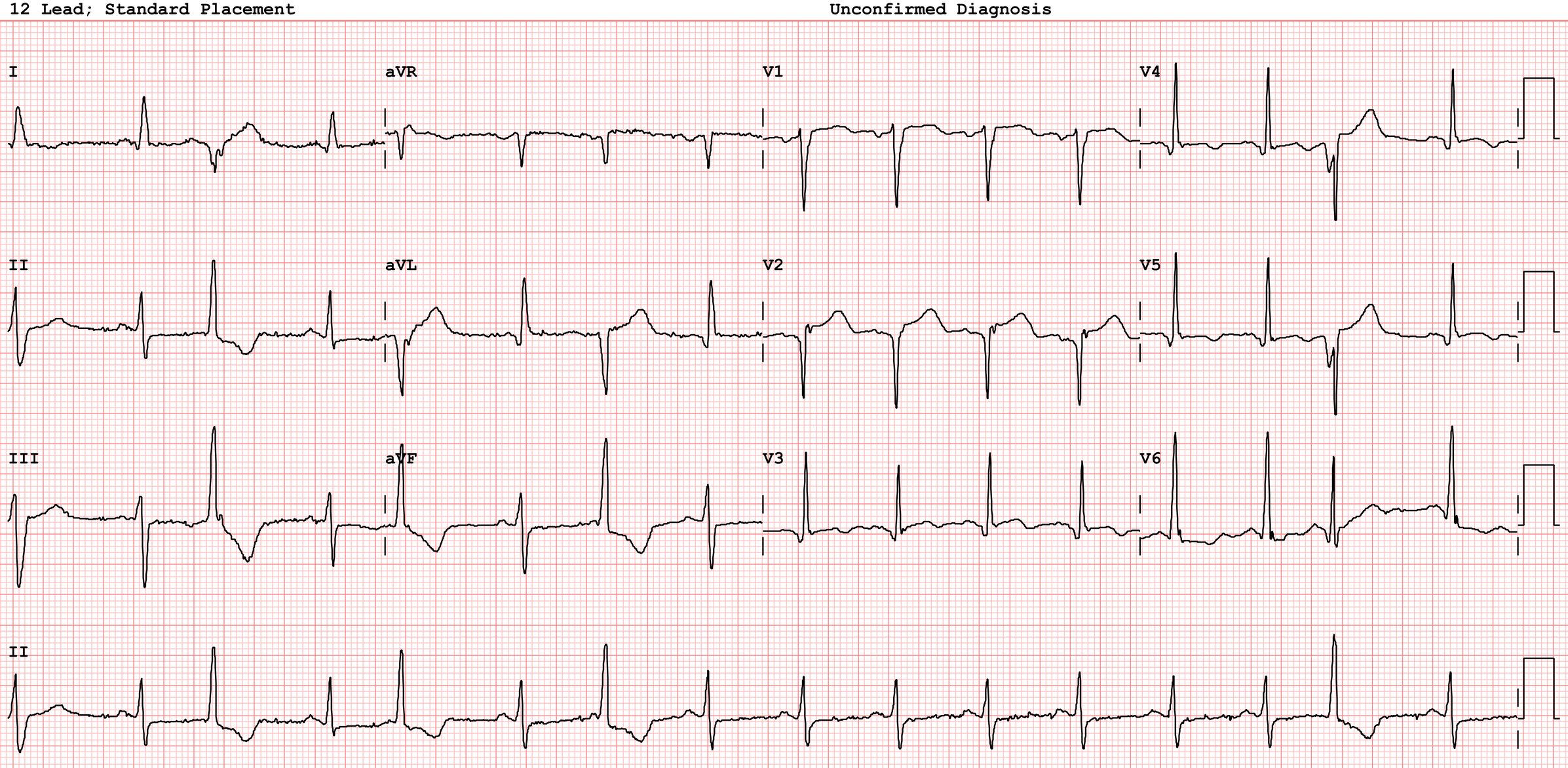
JANGA MALLAIAH 21/06/2021 14:07:34

46 Years Male SRINIVASA HEART CENTRE,HNK,WGL.

Rate	97	. SINUS TACHYCARDIA.....rate> 99
RR	619	. VENTRICULAR BIGEMINY.....bigeminy string>4 w/ V complexes
PR	135	. PROBABLE LEFT ATRIAL ENLARGEMENT.....P >50mS, <-0.10mV V1
QRSD	100	. BORDERLINE LEFT AXIS DEVIATION.....QRS axis (-15,-29)
QT	378	. ABNORMAL LATERAL Q WAVES.....Q >35mS, V5 V6 I aVL
QTcB	480	. PROBABLE ANTEROSEPTAL INFARCT, RECENT.....Q, ST>0.15mV, T neg, V1-V2
QTcF	444	
--AXIS--		
P	34	
QRS	-29	
T		

- ABNORMAL ECG -

12 Lead; Standard Placement Unconfirmed Diagnosis



Device: Speed: 25 mm/sec Limb: 10 mm/mV Chest: 10.0 mm/mV F 60~ 0.15-150 Hz 100B CL P?